APPLICATION OF CARDIAC MAGNETIC RESONANCE IMAGING (cMRI) IN EVALUATION OF MYOCARDIAL VIABILITY IN PATIENTS WITH CORONARY ARTERY DISEASE

By

Yasser Gamal Metwally Abouzeid*, Mostafa Fadel Sonbol*, Abdul Halim Mohammad Aboulmagd*and Mohammad Talaat Mohammad**

Department of Diagnostic & Interventional Radiology*, and Cardiology**, Faculty of Medicine, Al-Azhar University

Corresponding Author: Yasser Gamal Metwally Abouzeid,

Mobile: (+20) 1018258175, E-mail: yasserabozied42@gmail.com

ABSTRACT

Background: The principal goal of the evaluation of myocardial viability is to identify patients whose symptoms, exercise capacity, and long-term prognosis may improve after revascularization. Contrast enhanced cardiac MRI has developed as a promising imaging modality for the evaluation of myocardial viability which provides direct imaging of necrotic tissue with contrast and high spatial resolution.

Objective: To assess the role of cardiac MRI as a non- invasive tool in the evaluation of myocardial viability in patients with coronary artery disease.

Patients and Methods: The study included 25 patients diagnosed as having coronary artery disease (CAD), (age range, 28-68 years). All selected patients were subjected to cardiac MRI examination using 1.5-T MR system for studying myocardial function and viability. Comparison was made between echocardiography and cardiac MRI regarding segmental wall motion using the 17-segment model of the American Heart Association for assessment of myocardial function. Delayed-enhancement MRI was performed to determine myocardial viability and scarring while black blood T2W sequence with fat suppression was done to detect cases with acute infarction. Microvascular occlusion was diagnosed using early Gadolinium enhancement sequence.

Results: Good agreement between cardiac MRI and echocardiography regarding segmental wall motion with P-value of 0.065. Sensitivity and specificity of cardiac MRI for detecting SWMA were 93.6%, and 44.4% respectively. Myocardial viability was evaluated by cardiac MRI with the use of end-diastolic wall thickness, imaging of early and late enhancement after contrast administration. Late gadolinium enhancement allowed assessing state of myocardium and visualizing myocardial scar with its quantification. Two segments showed 1-25% transmural extent of myocardial wall infarction, while 120 segments showed 71-100% extent and 261 segments showed no enhancing scar.

Conclusion: Cardiac MR imaging is an effective and reliable method for the evaluation of myocardial function as compared to echocardiography. Also, it is effective and reliable method for the evaluation of myocardial viability being able to assess both the infarct size and transmurality and accordingly helps to predict functional recovery after revascularization.

Key Words: Ischemic Heart Disease (IHD), Segmental Wall Motion Abnormality (SWMA), Myocardial viability, Late gadolinium enhancement.

INTRODUCTION

Coronary Artery Disease (CAD) is a common morbidity among the aging population and has a significant mortality. The treatment strategies are frequently medical between treatment and revascularization however. not everv patient with CAD can benefit from coronary revascularization so, and assessment of viable myocardium has an important prognostic implication. Patients with a substantial amount of dysfunctional but viable myocardium are likely to benefit from coronary revascularization and may show improvements in regional and global contractile function, symptoms, exercise long-term capacity. and prognosis (Allman et al., 2012; Kaandorp et al., 2015 and Schinkel et al., 2017). Imaging modalities such as Positron Emission Tomography (PET) in combination with perfusion imaging or Photon Emission Single Computed Tomography (SPECT) have been used previously for the detection of myocardial viability however, these techniques are relatively time-consuming and expose the patient to radiation (Abdelrahman et al., 2016).

During the last two decades, Contrast Enhanced cardiac MRI (CE-MRI) has promising imaging developed as a modality for the assessment of myocardial viability. It provides direct imaging of necrotic tissue with high contrast and high spatial resolution. In patients with CAD, the transmural extent of the scar tissue which can be determined by cardiac MRI, predicts functional recovery after myocardial revascularization (Wagner et al., 2013; Schvartzman et al., 2013). Magnetic resonance imaging can assess

the myocardial viability through a series of different techniques which can assess metabolic, functional, and morphological alterations and tissue characteristics, in addition to evaluating cellular viability. The technique most widely used and with the greatest potential for clinical use is delayed myocardial enhancement. This technique can identify in a simple and objective way areas of hyper intense mvocardium signal in the after administration of the contrast agent, with excellent histologic correlation to characterize areas with infarction/ fibrosis (Souto et al., 2017).

PATIENTS AND METHODS

Study population:

This prospective study was performed upon 25 patients already diagnosed as having coronary artery disease, (age range, 28-68 years; 22 males & 3 females) between August 2020 and May 2021, Patients were referred to MRI unit the Department of Diagnostic and Interventional Radiology, at Al-Azhar University Hospitals in Cairo. Ethics Committee approval and informed written consent were obtained. Privacy and confidentiality of all patient data were guaranteed. All data provision were monitored and used for scientific purpose only.

All selected patients were subjected to cMRI examination using 1.5-T MR system for studying myocardial function and viability.

The inclusion criteria: patients with ischemic heart disease based on clinical symptoms and documented LV dysfunction by ECG, echocardiography in the cardiology department, history of percutaneous coronary intervention (11 patients) or previous attack of myocardial infarction (11 patients). Patients enrolled in this study had to fulfill the following criteria: sinus heart rhythm, the ability to hold breath for accepted time (10-20 seconds) and normal serum creatinine.

The exclusion criteria included hemodynamic instability, acute respiratory insufficiency, altered general status, the continuous need for monitoring incompatible with MRI confines, decompensated congestive heart failure (unable to lie flat during MRI), impaired excretory function (calculated renal Glomerular Filtration Rate less than 30mL/min/1.73 m2) unless on dialysis, history of nephrogenic systemic fibrosis, history of claustrophobia and the other general contraindication to MRI included:

Cardiac pacemaker, implantable defibrillator, cerebral aneurysm clip, neural stimulator (e.g., tens- unit), any type of ear implant, ocular foreign body (e.g., metal shavings), any implanted device (e.g., insulin pump), metal shrapnel or bullet.

All patients of our study were subjected to full history taking, clinical examination: Including general examination and local examination by cardiologist, ECG monitoring, echocardiography, and serum cardiac biomarkers estimation (e.g., troponin) and examination with cardiac MRI the studying of myocardial function and viability.

MR imaging protocol:

This prospective study was performed using cardiac MRI examinations for 25 patients on closed MRI machine, 1.5-T magnet resonance scanner (Philips Achieva, Netherland) at Al-Hussein University hospital in Cairo, at Diagnostic and Interventional Radiology department.

Localizer sequences in three orthogonal planes were taken followed by standard cardiac two- chamber and fourchamber views as well as Short Axis (SA) cine images in Steady State Free Precession (SSFP). All images were acquired during single breath-holds (end expiratory of about 9- 15sec.) with ECG gating. Acquisition parameters for twochamber and four-chamber views were: Repetition time msec/echo time msec. 4.2/1.8; flip angle, 55°; pixel size, 1.8-2.3mm; Field of View (FOV), 320mm2; matrix, 192.

Short axis cine images acquisition parameters were Repetition time msec/echo time msec, 4/1.6; flip angle, 55°; section thickness, 8mm; no gap; pixel size, 1.8-2.3mm; Field of View (FOV), 380 mm2; matrix, 280.

Contrast media was injected of about 0.2 mmol/kg body weight with acquisition of real-time retrospective gated dynamic cine SA view in three slices in free breathing (at rest). Then, Late Gadolinium Enhancement (LGE) images were obtained 10min after the injection of the contrast material using an Inversion Recovery (IR)sequence. Image acquisition was performed from the base to the apex in SA view and additionally in two chamber and four chamber views. Images were acquired during endexpiration breath hold.

Acquisition parameters of IR sequence are Repetition time msec/echo time msec, 7.4/3.4; section thickness, 8mm; no gap; Field of View (FOV), 380mm2; matrix, 224; TI, variable for every patient.

Data processing for MRI:

Functional image analysis:

Short axis CINE images were transferred to commercially available workstation for post-processing and image analysis.

The endocardial and epicardial borders of both ventricles were traced manually from the short axis images cine images during peak systole and end diastole giving global functional parameters (EF). The impact of IHD on regional function was assessed qualitatively using SA cine images (described as normal, hypokinetic, akinetic, or dyskinetic) using the 17segment model.

Morphological assessment:

The end diastolic wall thickness was assessed to detect cases with reduced end diastolic wall thickness in chronic state. Also, the functional 2 chamber and 4 chamber cine images were assessed for other associated abnormalities such as valvular lesion or intra-cavitary thrombus

The presence of edema to determine acute cases was assessed in the morphological short axis black blood T2WIs qualitatively as an area of high signal intensity than normal myocardium.

Viability analysis:

Visual assessment of early gadolinium enhancement images for the presence of any hypo-intense signal that denoted microvascular occlusion was also performed. Thereafter, visual assessment of late gadolinium enhancement images for the presence of scar tissue and its extent across the myocardial wall was performed using the identical 17- segment model. The basal, mid-ventricular, and apical segments were evaluated on shortaxis images, whereas the apical cap was evaluated in the two-chamber or fourchamber long-axis planes. Transmural extent of infarction was expressed as the following: 1-25% of left-ventricular wall thick- ness or 26-50% of LV wall thickness or 51-75% LV wall thickness and 76-100% of LV wall thickness.

Statistical analysis:

- •Statistical analysis was processed by using SPSS program, Version 16 of IL, USA.
- •For quantitative data, the range, mean, and standard deviation were calculated. For qualitative data which describe a categorical set of data by frequency, percentage or proportion of each category, comparison between two groups and more was done using Chi-square test and Fisher Exact test. For comparison between percent's testing of proportion was done (Ztest). Significance was adopted at p<0.05 for interpretation of results of tests of significance.
- •For people who had the characteristic (segmental wall motion abnormality), the number of people who tested positive and the number of people who tested negative were recorded. The same was done for people who didn't have the characteristic. People with the characteristic and tested positive (enhanced scared myocardium on LGE in cMRI) are the True Positives (TP). People with the characteristic (SWMA) and tested negative (no enhanced scared myocardium on LGE in cMRI) are the False Negatives

APPLICATION OF CARDIAC MAGNETIC RESONANCE IMAGING (cMRI)...⁶¹

(FN). People without the characteristic (No SWMA) and tested positive are the False Positives (FP). People without the characteristic and tested negative are the True Negatives (TN).

- •To calculate the sensitivity, TP was divided by (TP + FN).
- •To calculate the specificity, TN was divided by (FP + TN).
- •To calculate the Positive Predictive Value (PPV), TP was divided by (TP + FP).
- •To calculate the Negative Predictive Value (NPV), TN was divided by (TN + FN).
- •Accuracy, or efficiency, is the percentage of test results correctly identified by the test, i.e. (true positives + true negatives)/total test results= (T+ TN) / (TP + TN + FP + FN).

RESULTS

Among the twenty-five (25) patients included in our study, males represented 88% & females represented 12%. (22 males, 3 females), the age ranged between (28-68 years); with mean age: 48.68 years.

According to the predisposing factors for developing coronary artery disease, hypertension was the most common finding as it was seen in 17 patients (68%) followed by hypercholesterolemia which was present in 10 patients (40%) and then diabetes mellitus which was present in 7 patients (28%). 14 patients (56%) were smokers, 6 patients (24%) were drug addicts, 14 patients (56%) had positive family history of coronary artery disease (**Chart 1**).

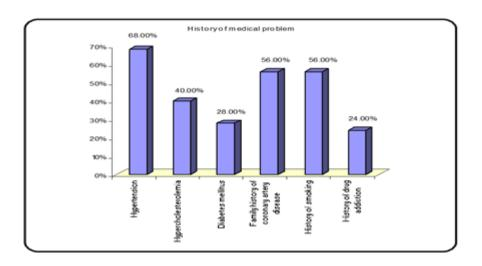

Good agreement between Echocardiography and MRI for the estimation of Ejection Fraction (EF) was noted. In this study, the mean EF by cMRI was 43.92% and the mean EF by echocardiography was 39.87% with mean difference was 4.05%.

As regard the detection of segmental wall motion abnormality, echocardiography showed that 149 segments were normo-kinetic while cMRI revealed that 140 segments were normokinetic. Also, echocardiography showed that 206 segments showed hypo-kinesia while cMRI showed that only 186 segments were hypo-kinetic. 67 segments were seen to be akinetic by echocardiography while 91 segments were seen to be akinetic by cMRI. Only 3 segments showed dyskinesia by echocardiography while, 8 segments showed dyskinesia by cMRI. So, there was difference between cMRI and echocardiography as regard detection of segmental wall motion abnormality as described however it is insignificant with the p-value=0.065 (**Table 1**).

Table (1): Segmental wall motion abnormality diagnosed by echocardiography
(ECHO) versus cardiac magnetic resonance imaging (MRI) among the
studied 25 patients having ischemic heart disease

studied 25 patients naving ischemic neart disease						
Variables	Segmental wall motion abnormality diagnosed by echocardiography (ECHO) versus cardiac magnetic resonance imaging (MRI) among the studied 25					Р
		pati	ents			
	ECH	IO	cMl	RI		
Type SWMA detected	N=425	100%	N=425	100%		
Normo- kinetic	109	35.1	140	33.0		
Hypokinetic	206	48.5	186	43.8	7.220	0.065
Akinetic	67	15.7	91	21.4	1.220	0.005
Dyskinetic	3	0.7	8	1.8		
	Affecte	ed segments o	letected by cM	RI:		
Segment 1	0	0	4	16.0	FE	0.110
Segment 2	1	4.0	5	20.0	FE	0.189
Segment 3	2	8.0	5	20.0	FE	0.417
Segment 4	1	4.0	4	16.0	FE	0.349
Segment 5	2	8.0	4	16.0	FE	0.667
Segment 6	1	4.0	4	16.0	FE	0.349
Segment 7	8	32.0	13	52.0	1.310	0.251
Segment 8	12	48.0	15	60.0	0.320	0.570
Segment 9	9	36.0	7	28.0	0.090	0.761
Segment 10	3	12.0	7	28.0	1.130	0.289
Segment 11	4	16.0	9	36.0	1.660	0.197
Segment 12	2	8.0	6	24.0	FE	0.267
Segment 13	12	48.0	17	68.0	1.310	0.252
Segment 14	16	64.0	16	64.0	0.000	1.000
Segment 15	3	12.0	6	24.0	FE	0.643
Segment 16	2	8.0	6	24.0	FE	0.247
Segment 17	7	28.0	8	32.0	0.000	1.000
All Segment	3	12.0	0	0	FE	0.235

Significant (p<0.05). FE: Fisher Exact test.

On comparing types of segmental wall abnormality detected by both echocardiography and cMRI, there was some difference in the type of SWMA as following (**Table 2**). It was found that 149 segments appeared to be normo-kinetic by echocardiography. Only 77 segments (51.7%) of them were normo-kinetic by both echocardiography and cMRI and 56

APPLICATION OF CARDIAC MAGNETIC RESONANCE IMAGING (cMRI)...

segments (37.6%) appeared normo-kinetic by echo, but they showed hypo-kinesia by cMRI. Also, 16 segments (10.7%) appeared normo-kinetic by echo, but they showed akinesia by cMRI.

Also, 206 segments appeared to be hypo-kinetic by echocardiography. Only 99 segments of them (48.1%) were hypokinetic by both echocardiography and cMRI and 51 segments (24.8%) appeared hypo-kinetic by echo, but they were normo-kinetic by cMRI and 52 segments (25.2% showed hypo- kinesia by echo but they were akinetic by cMRI. Moreover, 4 segments (1.9%) were hypo-kinetic by echo, but they were found to be dyskinetic by cMRI.

By echocardiography, 67 segments appeared to be akinetic. Only 23 segments (34.3%) of them were akinetic by both echocardiography and cMRI while 12 segments (17.9%) appeared akinetic by echo, but they were normo-kinetic by cMRI, and 31 segments (46.3%) showed akinesia by echo, but they were hypokinetic by cMRI. Moreover, 1 segment (1.5%) appeared akinetic by echo but it was found to be dyskinetic by cMRI.

 Table (2): Per-segment agreement between echocardiography and MRI as regards detection of SWMA in the 425 segments examined in 25 patients

SWMA by echo							
			Normal	Hypokinesia	Akinesia	Dyskinesia	Total
			77	51	12	0	140
	Normal	% Of count	51.7%	24.8%	17.9%	0%	33%
		Count	56	99	31	0	186
SWMA	Hypokinesia	% Of count	37.6%	48.1%	46.3%	0%	43.8%
by		Count	16	52	23	0	91
cMRI		% Of count	10.7%	25.2%	34.3%	0%	21.4%
		Count	0	4	1	3	8
		Dyskinesia	% Of count	0%	1.9%	1.5%	100.0%
		Count	149	206	67	3	425
	Total	% Of count	100.0%	100.0%	100.0%	100.0%	100.0%

For the prediction of the contractile reserve in the studied 25 patients, assessment of Segmental Wall Motion Abnormality (SWMA) identified with cMRI associated with scar tissue as diagnosed by LGE was studied in the collectively three vascular territories (LAD, LCX & RCA). A total number of 75 territories (in the studied 25 patients; three vascular territories in each patient) were studied. It was found that 58 territories of the 75 territories (77.3%) showed abnormal regional function, whereas 40 of them (53.3%) showed scar by LGE and 18 territories (24%) showed no scar. Seventeen segments (22.7%) showed no SWMA with only three of them (4%) showed scar by cMRI (**Table 3**).

The same was done for echocardiography and it was found that 56 territories of 75 territories (74.6%) showed abnormal regional function, where- as 36 of them (48%) showed scar by LGE and 20 territories (26.6%) showed no scar. Nineteen segments (25.4%) showed no SWMA with only five of them (6.7%) showed scar by cMRI.

Cardiac MRI provided the ability to differentiate cases with acute myocardial infarction from chronic cases using morphological black blood T2 weighted imaging with fat suppression and it was found that 12 patients (48%) showed abnormally high signal intensity in T2WI in the jeopardized myocardium denoting myocardial edema and hence acute myocardial infarction and 13 patients (52%) had chronic ischemic heart disease.

Table (3): The diagnostic value of SWMA identified with cMRI for the prediction of myocardial scar as diagnosed by cMRI in the three vascular territories (LAD, LCX, RCA)

(LAD, LCA,	· · · · · · · · · · · · · · · · · · ·						
	Myocardial scar by MRI						
		Scar	No Scar	Total			
		40	18	58			
SWMA detected	Motion abnormality	53.3%	24%	77.3%			
by cMRI		3	14	17			
	No Motion abnormality	4%	18.7%	22.7%			
	T-4-1	43	32	75			
	Total	57.3%	42.7%	100%			
Sensitivity	93.6%						
Specificity	44.4%						
Positive							
predictive value	68.8%						
(PPV)							
Negative							
predictive value	66.7%						
(NPV)							
Accuracy	72%						

APPLICATION OF CARDIAC MAGNETIC RESONANCE IMAGING (cMRI)....⁶⁵

With the use of LGE to detect myocardial scar tissue; 23 patients (92%) showed abnormal high signal intensity involving some segments denoting myocardial infarction and 2 patients (8%) showed no evidence of enhancing scar tissue denoting totally viable myocardium.

Regarding the extent of myocardial scar tissue, this study revealed that 2

segments showed 1-25% transmural extent of the myocardial wall infarction, 34 segments showed 26-50% transmural extent of infarction, 8 segments showed 51-70% transmural extent of infarction and 120 segments showed 71-100% transmural extent of infarction while 261 segments showed no enhancing scar tissue (**Table 4**).

in the 25 patients having ischemic h	eart disease were inc	cluded this study		
	The studied patients with ischemic heart disease (n=25)			
Variable				
	Ν	%		
(A) late gadolinium enhancement (LGE):				
• No scar tissue (totally viable myocardium)	2	8.0		
 Evident enhancing scar tissue 	23	92.0		
	Total number of studies 425 left			
(D) Extension of the second	ventricular segments in the 25 patients			
(B) Extension of the scar	included in the study			
	N=425	100%		
 No enhancing scar tissue 	261	61.41%		
 1-25% of myocardial wall 	2	0.47%		
 25-50% of myocardial wall 	34	8.00%		
 50-75% of myocardial wall 	8	1.88%		
 75-100 of myocardial wall 	120	28.24%		

Table (4): Late	gadolinium	enhancement	(LGE)	diagnosed	by	cardiac	magnetic
resor	ance imaging	g (cMRI) amon	g the stu	idied 425 lef	ft ve	ntricular	segments
in the	e 25 patients l	having ischemi	c heart d	lisease were	inc	luded this	s study.

By LGE, segment 13 (apical-anterior segment) which is a LAD territory was found to be the most affected segment (scarred) (noted in 15 cases: 60%).

The left anterior descending artery (LAD) was found to be the most affected coronary artery among the 23 patients

showing scar tissue on LGE being involved in 18 patients (78.3%).

Evidence of microvascular occlusion was found in 9 patients (39.1%) among the 23 patients who revealed scar tissue on LGE denoting poorer prognosis (**Table 5**).

 Table (5): Microvascular occlusion (MVO) diagnosed by cardiac magnetic resonance imaging (MRD) among the studied 23 patients showing scar tissue on LCE

muging (mille) uniong the studied ie putients showing studies of					
	The studied patients with ischemic heart				
Variable	disease (n=23)				
	Ν	%			
Microvascular obstruction (MVO):					
No	14	60.9			
Present	9	39.1			
Affected territory with MVO:					
Left anterior descending artery (LAD)	8	34.7			
Right coronary artery (RCA)	1	4.3			

DISCUSSION

Coronary artery disease, accounts for about 2/3 of cases of congestive heart failure and LV dysfunction which is often not the result of irreversible scar but rather caused by functional impairment of still viable myocytes, with the opportunity for improved function if coronary blood flow is re- stored. Those patients benefit from revascularization by Percutaneous Coronary Intervention (PCI) or bypass surgery so; it is important to identify viable myocardium in those patients to improve their long-term survival (Travin et al., 2015; Jorn, 2013).

However, revascularization procedures are as- sociated with a higher risk for preoperative complications and mortality in the same patient so, the distinction of viable and non-viable myocardium is important to select the patients who will benefit most from interventional or surgical revascularization and to prevent patients with scarred myocardium from risks of revascularization therapy (*Jorn JW*, 2013).

Non-invasive imaging plays an important role in patients with known or suspected myocardial infarction. It helps to assess myocardial perfusion, viability, thickness, motion, and the effects of fibrosis on the kinetics of radiolabeled and paramagnetic contrast agents. The commonly used imaging techniques are low dose dobutamine stress echo, SPECT and cMRI which provides not only morphological, but also functional and metabolic information on the heart (JORN J.W., 2013 and Thygesen & White, 2017).

Patient prognosis after an acute Myocardial Infarction (MI) is influenced by Left Ventricular (LV) function, infarct

size and the status of the microvasculature within the infarct zone. As a result, patient risk after an acute MI can be identified by multi-modality imaging approach with echocardiography, ventriculography, Cardiac magnetic Resonance and/or (CMR)imaging. CMR has the unique ability to assess global and regional LV function post-MI, quantify infarct size with Late Gadolinium Enhancement (LGE). assess the status of the microvasculature by identifying Microvascular Obstruction (MO), and evaluate the area at risk with T2-weighted imaging of myocardial edema. Thus, CMR is uniquely positioned to evaluate the post-infarct patient (Khan JN and McCann GP, 2017).

In clinical practice, various cMRI techniques are used to detect myocardial viability and accordingly predict regional wall motion improvement after revascularization therapy. They include cine imaging for regional and global systolic function, T2-weighted imaging with fat suppression for myocardial edema and area at risk, first-pass per- fusion imaging for microvascular occlusion (rest) and ischemia (rest-stress), late gadolinium enhanced imaging for detection and quantification of myocardial scarring and fibrosis (Appelbaum et al., 2019 and Dewey et al., 2016).

The aim of this study was to assess the role of cMRI as a non-invasive tool in the evaluation of myocardial viability in patients with ischemic heart disease.

Myocardial function can be assessed by cMRI and echocardiography. The latter is the most widely used technique due to its easy performance as a bedside rapid screening tool, no radiation exposure, and its cheap cost. However, sometimes there are difficulties in defining endocardial contours in patients with limited image quality and poor echo imaging window especially in patients with advanced pulmonary disease, high body mass index, and those who underwent thoracic surgery. So, echo cannot evaluate SWMA in all patients (*Appelbaum et al., 2019 and Dewey et al., 2016*).

Cardiac MRI is now considered the gold standard modality for the assessment of ventricular function and volumes. One of the major strengths of cMRI is the assessment accurate of ventricular function as the excellent visualization of myocardium and its endo-and the epicardial borders on cine MRI allows monitoring of changes in wall thickening and wall motion throughout the cardiac cycle and so, LV volumes and EF obtained by cMRI are highly accurate, reproducible, and well validated (Ku" hl et al., 2014; Pennell et al., 2014).

In the current study, myocardial contractility and function was assessed by both echocardiography and cMRI and results were compared. Good agreement between echocardiography and MRI for the estimation of Ejection Fraction (EF) was noted. The mean EF by cMRI was 43.92% and the mean EF bv echocardiography was 39.87% with mean difference was 4.05%. These findings agreed with Hoffmann et al., 2015 who stated that the mean differences between EF defined by echocardiography images and EF by cMRI were below 5%.

One of the important predictors of myocardial viability is regional contractility at rest as the aim of different treatment strategies is to preserve the contractile function of the heart (Gerber et al., 2011).

In the current study, SWMA was assessed by echocardiography for prediction of scar tissue. It was found that 56 territories showed SWMA; 36 (48%) of them showed scar by LGE and 20 territories (26.6%) showed no scar (i.e., 26.6% of territories are only dysfunctional and completely viable). 19 territories (25.4%) showed no SWMA with 5 of them showed scar by cMRI. So, sensitivity of echo for the detection of SWMA was 87.8%, its specificity=41.2, NPV=73.7% PPV=64.3%. and accuracy=66 %.

Two cMRI techniques are currently used to assess myocardial viability: Late gadolinium enhancement (LGE) CMR, a technique unique to cMRI that defines the trans-mural extension scar. of and dobutamine stress CMR (DSMR), a methdobutamine od analogous to echocardiography that measures the contractile reserve of dysfunctional myocardium and is interpreted by visual analysis.

In the current study, 2 segments showed 1-25% transmural extent of the myocardial wall infarction, 34 segments showed 26-50% transmural extent of infarction, 8 segments showed 51-70% transmural extent of infarction and 120 segments showed 71- 100% transmural extent of infarction while 261 segments showed no enhancing scar tissue however, no follow-up studies were performed for those patients to evaluate functional improvement after revascularization.

Souto et al., [7] have divided the groups of delayed enhancement into five, according to the probability of contractile

recovery of the studied segment. The first group included patients with no evidence of enhancing scar (i.e., zero fibrosis/ infarction), it showed a high probability (around 80%) of contractile improvement.

The second included patients with 1-25% trans- mural hyper-enhancement, the probability of improvement decreased to 60%. The third group included patients hyperwith 26-50% transmural enhancement, probability the of contractility improvement was around 40%. The fourth group included patients 51-75% transmural showing hypercontractility enhancement. the improvement was only about 10%. In this decision group, the between revascularization and clinical treatment had to be widely discussed as the risks of angioplasty or surgery may outweigh the benefits of revascularization. The fifth group comprises those having more than 75% of the area of the myocardial segment hyper-enhanced, the potential of contractile recovery is less than 1%.

In this study, we tried to evaluate other benefits of CMR over echocardiography in the detection of complications associated with ischemic cardiomyopathy such as thinning of myocardial walls, LV thrombus, valvular lesions, and micro-vascular occlusion.

In the current study, thinning of myocardial walls in the chronic state was detected by cMRI in 13 patients of the 25 patients (52%), only 1 patient (4%) showed LV wall thinning by both echocardiography and cMRI while the other 12 patients were assessed to have normal myocardial thickness by echocardiography.

In the current study, 3 patients (12%) were proven to have LV thrombus by cMRI **Figure (1)**, two of them (8%) had LV thrombus on MRI which was not appreciated by echocardiography and 1 patient (4%) was suspected to have LV thrombus by echocardiography, revealed to be free.

Also, cMRI was valuable in the diagnosis of valvular lesions as 7 patients (28%) were diagnosed to have valvular lesions by cMRI **Figures (3,4)**; only 4 of them (16%) showed valvular lesions by both echocardiography and cMRI and 3 patients (12%) were diagnosed to have valvular lesions by cMRI while they were assessed to have no valvular lesions by echocardiography.

In the current study, 9 patients of 25 patients (3 6%) had MVO appreciated on early gadolinium enhancement images as a zone of non-enhancement **Figure (2)** denoting the presence of acute myocardial infarction on top of ischemic heart disease however, no follow-up studies were performed for those patients to evaluate functional improvement after revascularization.

Morphological black blood T2weighted MRI can detect myocardial edema in patients with acute MI. Because both acute and chronic MI demonstrate gadolinium enhancement, late T2weighted MRI is useful to distinguish the acute infarction from chronic one. In acute MI, the myocardium that exhibits edema, but no late gadolinium enhancement, corresponds to the "area at risk". This can be used to guide targeted therapy at the vulnerable, but potentially salvageable myocardium, surrounding the necrotic and irreversibly damaged region (Ishida et al.,

2009). In the studied cases, it was found that 12 patients (48%) showed abnormally high signal intensity in T2WI in the jeopardized myocardium denoting myocardial edema and hence acute myocardial infarction **Figures (1,2)** and by its correlation with extension of the scar tissue in LGE, it was possible to determine the area at risk i.e., salvageable myocardium.

This study had a few limitations. First, the study included a relatively small number of populations to evaluate myocardial viability in patients with ischemic heart disease due to relatively short duration of the study and decreased referral of patients. Second, we were not able to perform dobutamine stress cMRI due to the risk of administering dobutamine infusion to a patient in the magnet as positive inotropic stimulation in patients with CAD is associated with a wellrecognized risk of eliciting arrhythmic or ischemic events and the position of the patient within the magnet impairs physician-patient interaction. In addition, the diagnostic utility of ECG monitoring is diminished within the magnetic field. So. as previously mentioned combination between LGE and SWMA by MRI can give an idea (although this can't be highly accurate) contractile reserve. about Another limitation was that no follow-up studies were performed for those patients to evaluate functional improvement after revascularization.

CONCLUSION

Cardiac Magnetic Resonance (cMRI) has proven to be a well-established method to assess myocardial viability through a series of different techniques. In cMRI examination, we were able to evaluate the following in one setting; assessment of both RV and LV function, volumetric assessment of RV and LV, differentiate acute from chronic cases, assessment of both infarct size and transmurality, assessment of RV involvement in the infarct, assessment of microvascular obstruction, detection of intracavitary thrombus and detection of valvular lesions.

REFERENCES

- 1. ABDELRAHMAN S.F., ALI M.T., SALEM M.A., et al. (2016): Utility of cardiac MRI in the assessment of myocardial viability: Evaluating its role using 3-T machine in correlation with SPECT. The Egyptian Journal of Radiology and Nuclear Medicine; 47: 73-81, 2016
- 2. ALLMAN K.C., SHAW L.J., HACHAMOVITCH R., et al. (2012): Myocardial viability testing and impact of revascularization on prognosis in patients with coronary artery disease and left ventricular dysfunction: A meta-analysis. J. Am. Coll. Cardiol.; 39: 1151-8, 2012.
- 3. APPELBAUM E.A., PETERS D.C., NEZAFAT R., et al. (2019): Left ventricular infarct size, peri-infarct zone, and papillary scar measurements: A comparison of highresolution 3D and conventional 2D late gadolinium enhancement cardiac MRI. J. Magn. Reson. Imaging; 30: 794-800, 2019.
- 4. DEWEY M., MULLER M., EDDICKS S., et al. (2016): Evaluation of global and regional left ventricular function with 16-slice computed tomography, biplane cine ventriculography, and two-dimensional transthoracic echocardiography comparison with magnetic resonance imaging. J.A.C.C.; 48: 2034-44, 2016.
- 5. EMERSON C., GUILHERME V., SARMENTO-LEITE R., et al. (2012): Assessing Myocardial Viability and Infarct Transmurality with Left Ventricular Electromechanical Mapping in Patients with Stable Coronary Artery Disease Validation by

Delayed-Enhancement Magnetic Resonance Imaging. Circulation; 6: 957-61, 2012.

- 6. GERBER B.L., ROCHITTE C.E., BLUEMKE D.A., et al. (2011): Relation between Gd-DTPA contrast enhancement and regional inotropic response in the periphery and center of myocardial infarction. Circulation; 104: 998-1004, 2011.
- 7. GROVER S., SRINIVASANA G. and SELVANAYAG- AMA J.B. (2011): Evaluation of Myocardial Viability with Cardiac Magnetic Resonance Imaging. Prog. Cardiovasc. Dis.; 54: 204-14, 2011.
- 8. ISHIDA M., KATO S. and SAKUMA H. (2019): Cardiac MRI in Ischemic Heart Disease. Circulation. J.; 73: 1577-88, 2019.
- **9.** JORN J.W. (2013): Assessment of myocardial viability by MR imaging. Journal of Eur. Radiol.; 13: 52-61, 2013.
- KAANDORP T.A., LAMB H.J. and WALL E.E. (2015): Cardiovascular MRI to assess myocardial viability chronic ischemic left ventricular dysfunction. Heart; 91: 1359- 65, 2015.
- 11. KHAN J.N. and MCCANN G.P. (2017): Cardiovascular magnetic resonance imaging assessment of outcomes in acute myocardial infarction. World Journal of Cardiology; 9: 109-33, 2017.
- 12. KÜHL H.P., SPUENTRUP E., WALL A., et al. (2014): Assessment of myocardial function with interactive non-breath- hold real-time MR imaging: Comparison with echocardiography and breath-hold cine MR imaging. Radiology; 231: 198-207, 2014.
- **13. PENNELL D.J., MOON J.C., FISHER N.G., et al. (2014):** Detection of apical hypertrophic cardiomyopathy by cardiovascular magnetic resonance in patients

with non- diagnostic echocardiography. Heart, 90: 645-9, 2014.

- 14. SCHINKEL A.F., BAX J.J., POLDERMANS D., et al. (2017): Hibernating myocardium: Diagnosis and patient outcomes. Cur. Probl. Cardiol.; 32: 375-410, 2017.
- **15.** SCHVARTZMAN P.R., SRICHAI M.B., GRIMM R.A., et al. (2013): non-stress delayed-enhancement magnetic resonance imaging of the myocardium predicts improvement of function after revascularization for chronic ischemic heart disease with left ventricular dysfunction. Am. Heart J.; 146: 535-41, 2013.
- 16. SOUTO A.L.M., SOUTO R.M., TEIXEIRA I.C., et al. (2017): Myocardial Viability on Cardiac Magnetic Resonance. Arq. Bras. Cardiol.; 108: 458-69, 2017.
- THYGESEN K., ALPERT J.S., and WHITE H.D. (2017): Uni-versal Definition of Myocardial Infarction. Journal of the American College of Cardiology; 50: 2173-95, 2017.
- TRAVIN M., and BERGMANN S.R. (2015): Assessment of Myocardial Viability. Semin. Nucl. Med.; 35: 2-16, 2015.
- **19. WAGNER A., MAHRHOLDT H., HOLLY T.A., et al. (2013):** Contrast-enhanced MRI and routine Single Photon Emission Computed Tomography (SPECT) perfusion imaging for detection of subendocardial myocardial infarcts: An imaging study. Lancet; 361: 374-9, 2013.

APPLICATION OF CARDIAC MAGNETIC RESONANCE IMAGING (cMRI)...⁷¹

تطبيق التصوير بالرنين المغناطيسي للقلب في تقييم مدى حيوية عضلة القلب في المرايين المحدية عضلة القلب في المرايين المحدية عضله متولى أبوزيد»، مصطفى فاضل سندل»، عبد الجليم محمد أبو المحد»،

ياسر جمال متولى أبوزيد*، مصطفى فاضل سنبل*، عبد الحليم محمد أبو المجد*، محمد طلعت محمد **

> قسم الأشعة التشخيصية و التداخلية * وقسم طب المخ و الاعصاب **، كلية الطب، جامعة الأزهر، القاهرة، مصر

> > E-mail: yasserabozied42@gmail.com

يعتبر فشل عضلة القلب من أكبر المشاكل في مجال أمراض القلب، وقد تبين أن أمراض الشرايين التاجية هي السبب الكامن وراء فشل عضلة القلب في أكثر من ٢٠٪ من هؤلاء المرضى. وغالبا ما تكون خطة العلاج إما عن طريق العلاج الدوائي أو إعادة سريان الدم للأجزاء التي لا يصلها الدم الكافي لتغذيتها نتيجة لاعتلال الشريان المغذي لها، ولذلك فإن تقيم مدى حيوية الجزء المعتل من عضلة القلب مهم وذلك لأن المرضى الذين يعانون من تكون ندبا بعضلة القلب لن يكون لهذا العلاج جذوى.

وقد وجد أن هناك تقنيات مختلفة للتصوير الطبي والتي تلعب دورا هاما في المرضى الذين يعانون من احتشاء عضلة القلب، حيث أنها تساعد على تقييم التروية القلبية وكذلك تقييم سمك وحركة الجزء المصاب من عضلة القلب. كما أنها تساعد على تقييم آثار تليف الجزء المصاب من عضلة القلب على حركية وامل التباين المستخدمة في التصوير. ومن تقانيات التصوير الشائع إستخدامها تصوير بطينات القالب باستخدام النويدات المشعة والتصوير بالرنين المغناطيسي. بينما يعتبر التصوير باستخدام الأشعة المقطعية على القلب وكذلك التصوير المقطعي بالإنبعاث البوزيتروني أقل شيوعا.

وقد برزت تقنية تصرير القلب بالرنين المغناطيسي كأداة قوية لتقبيم أمراض القلب والأوعية الدموية المختلفة، فهو يعتبر الطريقة المثلى في توصيف بنية ووظيفة عضيلة القلب، كما أنها مفيدة في تقييم حالات نقص تروية عضيلة

YASSER G. ABOUZEID et al.,

القلب ومدى حيوية الجزاء المصاب منها، وحالات احتشاء عضلة القلب وكذلك المرضى المصابين بأمراض ارتشاح عضلة القلب. إلى جانب ذلك وجد أنه يساعد في تحديد استراتيجية العملية الجراحية المثلي بما في ذلك معلومات عن إذا ما كان هناك ارتجاع بالصمام الميترالى او تمدد بجدار البطن.

يعتبر فهم أساسيات هذه التقنية (وهي تصوير القلب بالرنين المغناطيسي) وشروط السلامة أثناء التصوير من الأساسيات الهامة الإستخدامه بطريقة مثلي. وينبغي أن يستخدم في حالة إذا ما كانت معطيات طرق التصوير الأكثر شيوعا عنه غير كافية أو متعارضة مع بعضها البعض.

يرجع الفضل في النجاح في تقليل الوفيات الناتجة عن الإصابة بإحانياء عضلة القلب الحاد إلى طرق العلاج الحديثة والتي تساعد على إعادة سريان الدم في وقت مبكر إلى الجزء المصاب من عضلة القلب والذي يعاني من نقص التروية بالدم. و من المهم أن يؤخذ في الاعتبار أن إعادة سريان الدم إلى هذه الأجزاء المصابة بعد إنسداد الشريان التاجي لفترة طويلة قد يؤدي إلى مزيد من التحدهور، و هذه النتائج يمكن توقعها والكشف عنها حاليا باستخدام الرنين المغناطيسي.